Displaced Intra-Articular Calcaneal Fractures: Evaluation of Clinical and Radiological Outcome Following Open Reduction and Internal Fixation with Locking Branched Calcaneal Plate

Shrestha R,¹ Shrestha D,¹ Kayastha SR,¹ Winker H²

¹Department of Orthopaedics and Traumatology

Dhulikhel Hospital, Kathmandu University Hospital

²Department Orthopaedics and Traumatology

HELIOS Klinikum

Reichartstrasse 24

99094 Erfurt, Germany.

Dhulikhel, Kavre, Nepal.

Corresponding Author

Rohit Shrestha

Department of Orthopaedics and Traumatology

Dhulikhel Hospital, Kathmandu University Hospital

Dhulikhel, Kavre, Nepal.

E-mail: rohitshrestha79@gmail.com

Citation

Shrestha R, Shrestha D, Kayastha SR, Winker H. Displaced Intra-Articular Calcaneal Fractures: Evaluation of Clinical and Radiological Outcome Following Open Reduction and Internal Fixation with Locking Branched Calcaneal Plate. *Kathmandu Univ Med J* 2017;58(2):130-36.

ABSTRACT

Background

Calcaneal fractures are common, but are difficult to manage. Immediate concern is soft tissue problems, while long term concern is pain as a sequelae of subtalar arthritis. A consensus has not been reached in the management of calcaneal fractures.

Objective

This study aims to evaluate clinical and radiological outcomes of the patients managed with open reduction and internal fixation with Calcaneal Locking Plates for the displaced intra-articular calcaneal fractures presenting in Dhulikhel Hospital, Kathmandu University Hospital.

Method

This was a prospective study, conducted on displaced intra articular calcaneal fractures from January 2014 through December 2016. The patients underwent open reduction and internal fixation with Locking Branched Calcaneal Plates through the extensile lateral approach. Post-operatively, ankle was mobilized after two weeks. Weight bearing was started after 12 weeks. Patients were evaluated clinically with Maryland foot score and radiologically with measurements of Boehler's and Gissane angle.

Result

Twenty-two cases of calcaneal fractures managed with open reduction and internal fixation with Locking Branched Calcaneal Plates were available for final evaluation. Seventeen of the enrolled patients were males in their third decade of life. On average, calcaneal fractures were operated on seven days after the injury. Sanders Type II were seen in 68.2% of the cases and Sanders Type III were in 31.8%. Mean follow-up duration was 21.5 months. The average Maryland foot score was 77.27. Seventeen cases (77.13%) had good, four cases (18.2%) had fair, and one case (5.5%) had poor outcome score. There was statistically significant improvement in Boehler's and Gissane angle across all enrolled patients.

Conclusion

Displaced intra-articular calcaneal fractures treated operatively with open reduction and internal fixation with Locking Branched Calcaneal Plates through the extended lateral approach, with proper planning of operation and surgical techniques in soft tissue handling, results in good clinical as well as radiological outcomes.

KEY WORDS

Boehler's angle, calcaneum, calcaneal locking plates, maryland foot score, ORIF

INTRODUCTION

Calcaneal fractures, which account for 2% of total fractures, are one of the most common fractures of the foot.1-7 There is controversy whether to manage these fractures conservatively or open reduction and internal fixation (ORIF). ORIF with Locking Branched Calcaneal Plate (LBCP) has better radiological and functional outcomes when they are reviewed over the long-term.^{8,9} The drawbacks to ORIF with LBCP are the complications related to soft tissue damage, such as skin break down, surgical site infection and necrosis. However, the risk of soft tissue damage can be mitigated with meticulous soft tissue handling and strict adherence to surgical principles. 10 Conservative management reduces the likelihood of soft tissue complications but has drawbacks such as: increased risk of chronic pain, gait abnormality, prolonged recovery, short and wide heel, sub-fibular impingement, disparity in height and increased morbidity which can be minimized by ORIF.¹¹

The available literatures provide insufficient evidence regarding best management strategy for these fracture. The paucity of literature about the operative management from our part of the world has made it difficult to follow evidence based practice for our patients. The current study evaluates clinical and radiological outcome of patients with intra-articular calcaneal fracture managed with ORIF with LBCP for calcaneal fractures.

METHODS

A prospective quantitative descriptive cohort study was carried out over three years, from January 2014 to December 2016, in all consecutive cases of closed displaced intra-articular fractures of calcaneum in skeletally mature patients that presented to the Department of Orthopaedics and Trauma of Dhulikhel Hospital, Kathmandu University Hospital, after obtaining ethical clearance from the Institutional Review Committee. Out of total 38 cases of calcaneal fractures that ware managed during the study period, 25 cases were eligible for the study and 22 cases were available for final follow up. Open calcaneal fractures, patients unwilling for the operative management, skeletally immature patients, cases managed conservatively were

excluded from the study. Written informed consent was obtained from all patients to be managed with ORIF with LBCP. The data were recorded in proforma including: epidemiological information, fracture details from X-rays and CT scans, preoperative, perioperative, and postoperative details including wound condition.

Procedure details

The operation was carried out with the patient in lateral decubitus position with the affected side up and using extensile lateral incision with elevation of single full thickness skin flap up from the bone. Instead of using tooth forceps, tissue was reflected with a penfield and held with the use of three 2 mm Kirschner wires at the lateral surface of the talus. On the bulged lateral wall of the fractured calcaneum, a window was opened by elevating the bone flap, through which the depressed fragment was elevated, anatomically reducing the articular surface of the calcaneum. (Figure 1a-c) The reduction was confirmed by visualization through talo-calcaneal joint and also by lateral view of calcaneum in C arm. (Figure 1d,e) The bone flap was then turned down, to closed the window. The reduction was temporarily held in place with a K wire that was passed from heel through the calcaneum to the talus. An appropriate sized branched calcaneum locking plate was placed on the lateral wall of the calcaneum and initially fixed with non-locking cortical screws, in order to generate good lag effect allowing proper buttressing of the plate onto the lateral wall of calcaneum. Then, the nonlocking cortical screws were replaced by the locking ones ensuring the stable fixation of the plate. (Figure 1f) The wound was then irrigated and closed in two layers: three to four polygalactin sutures for subcutaneous tissues and tension free polypropylene sutures for skin over an eight French closed suction drain. The ankle and foot were padded well and splinted with Short Leg Back Slab (SLBS) in neutral position.

Post-operatively ankle was elevated over a pillow, intravenous cefuroxime 750mg q8h was given for 48 hours followed by oral cefuroxime for five days. Wound was inspected and drain was removed on the second postoperative day. Five to seven days post-operatively, once the wrinkle sing appeared, ankle range of motion

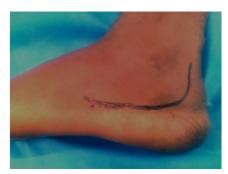

proposed the skin incision marking

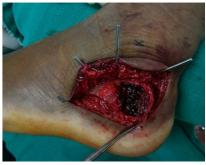

Figure 1a Extensile lateral approach showing Figure 1b Full thickness skin flap raised and hold by 3 K wires, visualizing the lateral surface of calcaneum, "opening a window"

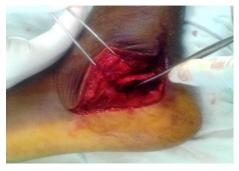

Figure 1c Reduction done through the "window"

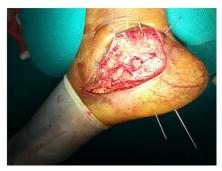

Figure 1d K wires used for provisional reduction

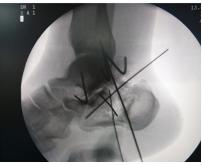

Figure 1e Reduction is verified radiologically under C arm

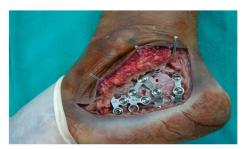

Figure 1f LBCP is used to buttress the lateral surface of calcaneum

exercises were begun. The patients were discharged with advice of suture removal on fourteenth postoperative day. Patients were advised to continue SLBS for total of six weeks post-operation with intermittent range of motion exercises. Weight bearing was started on 12th weeks post operation. At the final follow up, the functional outcome was assessed with Maryland foot score by an orthopaedic surgeon or a physiotherapist and the radiological outcome by Boehler's Tuber and Gissane angles on lateral view of ankle X-ray. (Annex 1)

Data were analysed using Wilcoxon paired test and statistical significance was set at 0.05.

RESULTS

Twenty-two cases of calcaneal fractures managed with ORIF and LBCP were available for final evaluation. Clinical outcome, as measured using the Maryland foot score, showed majority of the patients had a good outcome. (Figure 2) (Table 1) Radiological assessment comparing preoperative to post-operative improvement in Boehler's and Critical angle of Gissane showed significant improvement after ORIF with LBCP. (Figure 3) (Table 2)



Figure 2. Clinical outcome at 2 year follow up (squatting and crossed leg sitting)

Table 1. Clinical Outcome

Functional Outcome	Number (%)
Maryland foot score (Mean ± SD)	77.27 ± 8.04
Excellent (90-100)	0
Good (75–89)	17 (77.3)
Fair (50–74)	4 (18.2)
Poor (<50)	1 (5.5)
Overall	22 (100)

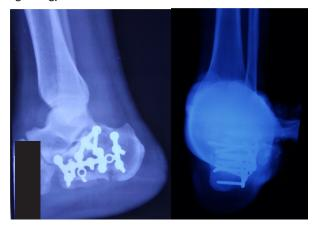

Figure 3. Post operative X-rays at 2 year follow up

Table 2. Radiological outcome and relation of Boehler's and Gissane angle with functional outcome

	Maryland foot score		P value	
Boehler's Angle	Good	Fair and Poor	Over all	
Pre-OP	0.3	1	0.45	p < 0.0001
Post-Op	29.3	21	27.4	Wilcoxon matched pairs test
Gissane Angle				
Pre-Op	147.7	148.6	147.6	P < 0.0001
Post-Op	116.1	136	121	Wilcoxon matched pairs test

Table 3. Demographic information

Demographic Information			
Distribution	Kavre: 8 (36.4%) Sindhupalchowk: 6 (27.3%) Bhaktapur: 4 (18.2%) Others: 4 (18.2%)		
Age	Mean: 36 years ± 12 years Range (17 to 60 years)		
Gender	Male : Female = 17:5 (Male : 3.4 times more)		
Laterality	Right : Left = 11:9		
Injury to Operation duration	Mean : 7 days ± 4.8 days Range : (1 to 20) days		
Operation to Discharge duration	Mean: 5.6 days ± 2.5 days Range: (2 to 12) days		

The average age of cohort members in this study was 36 years. Male preponderance was observed with male to female ratio of 3.4:1. (Table 3) The majority of the cases presented with isolated injuries however, some fractures occurred in patients along with multiple traumatic injuries (spine injuries being most common) that were managed appropriately. (Table 4) After arrival in the Emergency Department or Orthopedic Outpatient Department, each patient underwent an X-ray and a CT scan of the calcaneus. (Figure 4) Fifteen patients had Sanders Type II fractures and seven patients had Sanders Type III fractures. However, there were no Sanders I and IV type fractures in the current study. (Table 5) In average, the final follow-up was 21.52 months post-operation with a range of 11 to 39 months.

Table 4. Associated Injuries along with calcaneum fractures.

Type of Injury	Number	Management
Spine Fractures	3	Posterior stabilization with Pedical screw fixation Conservative management
Contralateral Calcaneum Fracture	2	Both managed conservatively with short leg cast
Ipisilateral distal Femur Fracture	1	Distal Femur Locking Plate
Contralateral distal tibia Fracture	1	Distal tibial locking plate
Metatarsals Fracture	1	Closed Reduction Percutaneous Pining
Shoulder Dislocation	1	Conservative management
None (isolated injury)	13	

Table 5. Fracture patten

Sanders Classification of Calcaneum			
		Type II	
2A	6		
2B	8		15 (68.2%)
2C	1		
		Type III	
3 AB	4		
3 AC	2		7 (31.8%)
3 BC	1		

Four patients developed local complications. Two patients had superficial wound infections with sero-sanguineous discharge, but negative culture. The infections improved with repeated dressing and local wound care. (Figure: 5) One patient had superficial skin necrosis which was treated with debridement. Another patient at six months postoperation had painful subluxation of the peronei tendon which limited his day to day activities and quality of life. This patient was managed with re-exploration and repair of the retinaculum, after which his symptoms improved. Seven patients had longer hospital stays (more than five days): three of those patients had local complications; other three had associated fractures such as tibia, femur, or spine from which they were recovering and one patient had no significant medical problems, but stayed longer despite advice of discharge.

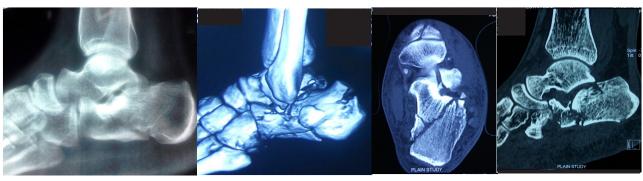

Figure 4. Pre operative x rays and CT scans

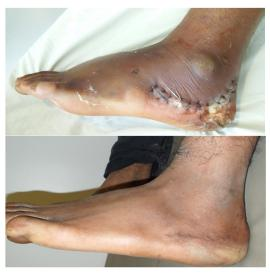

Figure 5. Post operative superficial wound infection, After the wound is healed, 2 year follow up.

DISCUSSION

Recent trend shift from conservative to operative management of displaced calcaneal fractures has been observed.¹²⁻¹⁴ In our department, until early 2014, we were managing these cases predominantly with closed reduction with pins and plaster casts or screws. With availability of equipment such as locking plates and improvements in technical skill, especially in the handling of the soft tissue, we have seen a gradual shift to operative management in recent years.

The majority of the patients in this study were males in third decade of life and spine injuries were the most common associated injuries. This trend was reported by other similar studies. ^{15,16} Most males in this age group are engaged in agricultural or industrial work and are at risk for these types of injuries.

Timing of the surgery is crucial because surgery performed too early, when there is swelling and blister, may be associated with increased perioperative risk of skin break down and infection. Surgery performed too late risks an increased difficulty in reduction. Our time frame from injury to surgery was comparable with other literatures. In our study, the mean injury to operation time was 7 days with a range of 1 to 19 days. Our operation timing was primarily determined by the soft tissue status which was determined by reduction of swelling and appearance of the wrinkle sign. Importantly, the workload and priority of trauma victims had an impact on time to surgery since the majority of the cases in this study were the earthquake victims of the earthquake that took place in Nepal in the year 2015. Zwipp et al from Germany had an average injury to surgery interval of 8.8 days with a range of 0 to 23 days. Lakhey et al. from Nepal had an average time to operation of 11.8 days with a range of 10 to 15 days. Another study by Jain et al. and Joshi et al. from India, operation was performed within mean 9.2 days with a range of 2 to 19

days and a mean of 6.5 days with the range of 2 to 14 days respectively. 15-18

The patients enrolled in this study predominantly had Sanders type II and few had Sander III calcaneal fractures. Kumar et al cited a Sanders type II as the most common fracture type with 47% of cases. However, Joshi et al. had majority (41.93%) of fractures, of Sander III. Sanders classification, a CT based classification, is a little bit cumbersome however it has the advantage of assisting in formulation of a surgical plan. 16,19,20

Though some studies suggest there is no significant difference in clinical outcome of operative versus conservative management, there are some recent literatures which suggest that the outcomes are more favorable with operative management.21 Joshi et al. had an average Maryland foot score of 83.68 in their study of surgically treated calcaneal fractures and 61.76% had good results.16 In another study evaluating functional out come by the same scoring system for calcaneal fractures and managed with locking plates, Kumar et al. showed gradual improvement of the score over the time from the first follow-up visit at 6 weeks post-operation with 93% of cases graded fair and 7% graded poor, to the final the final follow-up visit at one year with 97% of cases graded as excellent.²⁰ Similarly, Zwipp et al., Lakhey et al., and Jain et al. had shown excellent to good results with operative management, though they used different scoring system for the functional outcome measurement, namely, Merle d'Aubigne score, Modified Rowe's Score, and American Orthopaedics Foot and Ankle score respectively. 15,17,18 In this study, Maryland foot score was used and the average score in the final follow up was 72.7 with a range of 60 to 80. We did not have any patients with an excellent result and one patient had poor result, however there were significant number of good results (77.3 %). Our findings are consistent with the literatures showing better results with operative management. 15-18 We expect that with time, the average Maryland foot score is expected to improve further with continuous physiotherapy.

We have observed a statistically significant overall improvement in the preoperative versus postoperative Boehler's angle as well as in Gissane angle. We have observed a positive correlation between the amount of restoration of Boehler's and Gissane angles in relation to better functional outcome score. Patients with Good clinical outcome had better restored Boehler's and Gissane angles compared to the patients with Fair and Poor outcome. A similar trend is found in a study by Kulkarni et al. and Makki et al. however direct comparison of those findings to ours is challenging since they used the Creighton-Nebraska score for assessing the functional outcome.^{22,23} Meena et al. in a meta-analysis of randomized controlled trials of operative versus non-operative treatment for calcaneal fractures, favors operative management and concludes that functional outcome is better and pain is less when post-operative Boehler's angle is restored and anatomic reduction is achieved.8

Despite many advantages, operative management is not without some risks. The main complications those appear in the literature are wound dehiscence, necrosis and infections. We had three patients (13.6% of our cohort) with wound problems but with conservative management their wounds' condition improved. Joshi et al. had 8.8% of their cohort with wound issues, Zwipp et al. had 13.2%, Jain et al. had 19.2% and Lakhey et al. had 25% of the cases with wound related problems. 15-18 Other notable complications that the literature mentions are broadening and varus of heel, subtalar impingement, and subtalar arthritis. We encountered only a single case of peroneal tendon subluxation that needed re-exploration with retinacular repair, otherwise no major complications occurred. This may be because we had smaller cohort size and relatively shorter time for final follow-up, in average 21 months. Complication rates as high as 54% have been reported in patients with operative management, hence the literature suggests proper patient selection is important. Patients with comorbidities like peripheral vascular disease, diabetes mellitus, and tobacco smoking are not good candidates for operative management.

The measurement tool for functional outcome (Maryland foot score) has not been translated and validated in the

local language and context. This could have had an impact in our observations. Other limitations in our study were relatively shorter average final follow-up time and single centre study of single cohort only.

CONCLUSION

Open reduction and internal fixation with locking branched calcaneal plates through the extended lateral approach results in a good clinical and radiological outcome in the management of displaced intra-articular calcaneal fractures. Proper patient selection, planning of operation, and proper surgical techniques, especially in regard to soft tissue handling are necessary in order to avoid wound complications and ensure the better outcomes for the patients.

ACKNOWLEDGEMENTS

We would like to thank all the staffs of orthopedic department for supporting this research directly or indirectly with patient evaluation, care, and follow-up. Dr. Bikesh Shrestha and Dr. Sunil Thapa are acknowledged for their contribution in data entry process.

REFERENCES

- Rodríguez SR, Garduño RB, Raygoza CO. Surgical treatment of calcaneal fractures with a special titanium AO plate. Acta Orthopedica Mexicana. 2004;18(Suppl. 1):34-8.
- Fitzgibbons TC, McMullen ST, Mormino MA. Fractures and dislocations of the calcaneum. In: Bucholz RW and Heckman JD Eds. Rockwood and Green's Factures in adults, Vol.3, 5th ed. Philadelphia: Lippincott Williams & Wilkins, 2001: 2133-2179.
- 3. Sanders R. Displaced intra-articular fractures of the calcaneus. *J Bone Joint Surg Am.* 2000;82(2):225-50.
- Giachino AA, Uhthoff HK. Intra-articular fractusres of the calcaneus. J Bone Joint Surg Am. 1989;71(5):784-7.
- Paley D, Hall H. Intra-articular fractures of the calcaneus. A critical analysis of results and prognostic factors. J Bone Joint Surg Am. 1993;75(3):342-54.
- 6. Sanders R. Intra-articular fractures of the calcaneus: present state of the art. *J Orthop Trauma*. 1992;6(2):252-65.
- Simpson LA, Schulak DA, Spiegel PG. Intraarticular fractures of the calcaneus: a review. Contemp Orthop. 1983;6(1):19-29.
- 8. Meena S, Gangary SK, Sharma P. Review article: Operative versus nonoperative treatment for displaced intra-arrticular calcaneal fracture: a meta-analysis of randomized controlled trials. *J Orthopedic Surg.* 2016;24(3):411-6.
- Leung KS, Yuen KM, Chan WS. Operative treatment of displaced intraarticular fractures of the calcaneum: middle-term results. *J Bone Joint Surg Br.* 1993;75:196-201.
- Rammelt S, Zwipp H. Fractures of the calcaneus: current treatment strategies. Acta Chir Orthop Traumatol Cech 2014;81:177-96.

- 11. Crosby LA, Fitzgibbons T. Intraarticular calcaneal fractures. Results of closed treatment. *Cli Orthop Relat Res.* 1993;290:47-54.
- 12. Zwipp H, Rammelt S, Barthell S. Fracture of the calcaneus. *Unfallchirug*. 2005;108:737-48.
- 13. Brauer CA, Manns BJ, Ko M, Donaldson C, Buckley R. An economic evaluation of operative compared with nonoperative management of displaced intra-articular calcaneal fractures. *J Bone Joint Surg.* 2005;97:2471.0
- 14. Lim EV, Leung JP. Complications of intra-articular calcaneal fracture. *Clin Orthop Relat Res.* 2001;391:7-16.
- 15. Jain S, Jain AK, Kumar I. Outcome of open reduction and internal fixation of intraarticular calcaneal fracture fixed with locking calcaneal plate. *Chinese J of Traumatology*. 2013;16(6):355-60.
- Joshi J, Gupta A, Menon H, Patel M, Lakhani D. Functional outcome of surgically treated sanders types II, III, IV calcaneal Fractures: An observational study. *IJSS Journal of Surgery*. 2015;2:1-7.
- 17. Zwipp H, Rammelt S, Barthel S. Calcaneal fractures open reduction and internal fixation (ORIF). Injury, Int. J. Care Injured. 2004;35:46-54.
- Lakhey S, Manandhar RR, Pradhan RL, Pandey BK, Sharma S, Rijal KP. Functional outcome of operatively treated displaced intra-articular calcaneal fractures using two parallel contoured reconstruction plates. KUMJ. 2010;8(1):12-7.
- Sanders R, Fortin P, Dipasquale T, WallingA. Operative treatment in 120 displaced intraarticular calcaneal fractures results using a prognostic Computed Tomography scan classification. Clin Res. 1993;290:87-95.
- 20. Kumar S, Krishna LG, Singh D, Arora S. Evaluation of functional outcome and complications of locking calcaneum plate for fracture calcaneum. *J clinical Orthop and Trauma*. 2015;6:147-52.

KATHMANDU UNIVERSITY MEDICAL JOURNAL

- 21. Buckley R, Tough S, McCormack R, Plate G, Petrie D, Galpin R. Operative compared with nonoperative treatment of displaced intraarticular calcaneal fracture A prospective, randomized, controlled multicentral trial. *J Bone Joint Surg Am.* 2002;84(10):1733-44.
- 22. Kulkarni HG, Gaonkar KL, Patel NS. Plating for intra-articular calcaneal fractures. Is it an overkill? *J Clinical Orthop and Trauma*. 2015; 6: 153-9
- 23. Makki D, Alnajjar HM, Walkay S, Ramkumar U, Watson AJ. Allen PW. Osteosynthesis of displaced intra-articular fractures of the calcaneum. *J Bone Joint Surg Br.* 2010;92-B693-700.

Annex 1. Maryland Foot Score

1. Pain	
None: including with sports	45
Slight: no change in ADLs or work ability	40
Mild: minimal change in ADLs or work	35
Moderate: significant decrease in ADLs	30
Marked: during minimal ADLs, e.g., bathroom, simple housework. Stronger, more frequent analgesics	10
Disabled: unable to work or shop	5
2. Function	
Gait	
Distance walked	
Unlimited	10
Slight limitation	8
Moderate limitation (2–3 blocks)	5
Severe limitation (1 blocks)	2
Indoors only	0
Stability	
Normal	4
Weak feeling-no true giving way	3
Occasional giving way (1–2 mos)	2
Frequent giving way	1
Orthotic device used	0
Support	
None	4
Cane	3
Crutches	1
Wheelchair	0
Limp	
None	4
Slight	3
Moderate	2
Severe	1
Unable to walk	0
Shoes	
Any type	10
Minor concessions	9
Flat, laced	7
With orthotics	5
Space shoes	2
Unable to wear shoes	0