Case Note

# Intra-abdominal abscess presenting as a thigh abscess

Chaudhary D<sup>1</sup>, Magar A<sup>2</sup>, Thapa P<sup>3</sup>, Singh DR<sup>4</sup>, Sharma SK<sup>5</sup>

<sup>1</sup>MO, <sup>2</sup>International advisor studentBMJ, <sup>3</sup>Lecturer, <sup>4</sup>Consultant, <sup>5</sup>HOD, Department of Surgery, Kathmandu Medical College

#### Abstract:

Secondary thigh abscesses are rare, and their cause is often obscure. We report a case of an elderly diabetic who presented with thigh abscess secondary to tuberculous sacroilitis.

**Key words:** Secondary thigh abscess, retroperitoneal abscess, tuberculous sacroilitis

#### Case history

A 61 year old male with known history of diabetes mellitus and on oral hypoglycaemic agent presented with diffuse swelling and pain on left thigh for three days and reducible left inguinal swelling for longer duration (see Fig 1 & 2). On the day of admission his blood sugar was under control but the count was raised with neutrophilic predominance. The clinical impression was left thigh abscess with left sided reducible indirect inguinal hernia.

The patient was taken to operation theatre and 500 ml of frank pus was drained by making two longitudinal incisions on medial and anterolateral aspect of thigh. Since then pus started pouring from the wound sites without any signs of improvement. On the tenth post operative day, the inguinal mass became irreducible. Our clinical impression was left irreducible indirect inguinal hernia and surgery was planned. On exploration femoral and inguinal extension of retroperitoneal abscess was found. Retroperitoneum was reached by extending the inguinal incision laterally and deepening it lateral to the deep inguinal ring, 1500 ml of pus was drained. There was no evidence of hernia. All wounds were irrigated and drained.

Pus culture report showed polymicrobial flora (E. coli, S. aureus). Barium enema done to rule out colonic pathology was inconclusive. X-Ray of dorsolumbar spine showed degenerative changes of lumbar disc, margin of sacroiliac joint was irregular, wide and eroded suggestive of tubercular sacroilitis (see Fig 3). Thus with diagnosis of tubercular sacroilitis with secondary infection patient was treated with antibiotics and anti tubercular drugs. The patient improved clinically and radiologically in a month's time.

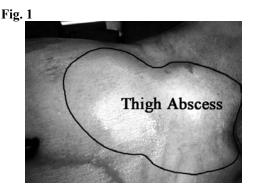

Fig. 2



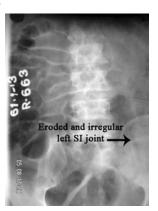

Correspondence:
Dr. Dipendra Chaudhary,
Kathmandu Medical College,
GPO BOX NO. 21266
Sinamangal,Kathmandu, Nepal
E-mail: dipen262@hotmail.com

## **Case Discussion**

Thigh abscesses secondary to abdominal pathology have been reported in various literatures. Rotstein OD et al in their review of literatures reported 46 cases of thigh abscesses due to carcinoma of colon and diverticulitis as the leading sources<sup>1</sup>.

Rivera et al reported an uncommon presentation of retroperitoneal abscess as a painful inguinal swelling in a diabetic patient<sup>2</sup>. Lorimer and Eldus reported three cases of invasive clostridium septicum infection associated with colorectal carcinoma<sup>3</sup>. Haiart et al reported leg pain as the sole mode of presentation for five cases of diverticulitis<sup>4</sup>. On occasions intraabdominal manifestation may remain occult and extra abdominal manifestation may be the only presenting symptoms. The etiology is usually suggested by the side of presentation.

The left thigh abscess is associated with sigmoid diverticulitis and rectal diseases. The right is associated with caecal carcinoma and perforated retrocaecal appendicitis. Peacock JE reported a case of unusual presentation of tuberculous spondylitis<sup>5</sup>. The disease was complicated by fistulous involvement of the sigmoid colon which led to bowel perforation and dissection of the resulting retroperitoneal abscess into the thigh. The clinical presentation as that of polymicrobial soft tissue abscess with the tuberculous etiology delineated only on further evaluation. Various routes have been identified to reach extra abdominal sites from intraabdominal infection. Routes of entry are summarized in the table below (modified after Mair et al)<sup>6</sup>.

Route	Tissue plane
Deep to inguinal	Psoas sheath
ligament	
	Femoral sheath
	Femoral canal
Fibro-osseus canals	Sacrociatic notch
	Obturator foramen
From abdominal	Subcutaneous
wall	
Direct	Penetration of pelvic
	floor
Generalized	Septicemia/soft tissue
cellulitis	plane

The retroperitoneal perforation of appendix and the extension of infection through the sacrosciatic notch had been reported by EL-Masry NS and Theodorou NA<sup>7</sup>. Gatt D published the appendix sepsis tracking

along the lateral cutaneous nerve of the thigh<sup>8</sup>. In this case, the left tuberculous sacroilitis presented as the left thigh abscess. We observed the route of spread was through femoral canal and subcutaneous extension of the pus was through the inguinal canal reaching the superficial inguinal ring.

Tuberculous arthritis typically occurs monoarticular arthritis. In case of sacroiliac joint involvement, it is usually unilateral with common manifestations of pain, cold abscess, draining sinus and fever. Radiology may play an important role in suggesting and establishing the diagnosis. CT scan is even more sensitive than physical examination in detecting soft tissue gas and may be very helpful demonstrating retroperitoneal and psoas abscess. In a plain radiograph soft tissue swelling may be the only abnormal finding. In tuberculosis of SI joints erosion of the adjoining surfaces of the joints results in the joint space, which is occupied mainly by tuberculous granulation and fibrous tissue. Marginal sclerosis is also commonly associated. Harwood Nash et al have brought up the classic triad of radio logic findings known as the Phemister Triad in tuberculous arthritis, which consists of juxtaarticular osteoporosis, marginal bone erosions and gradual narrowing of joint spaces<sup>9</sup>. In some instances, nuclear medicine scans such as a Gallium scan and MRI have been used for early diagnosis.

## Conclusion

It is imperative to recognize the undergoing etiologic process because mere drainage of the abscess with or without antibiotics results in 53% mortality. The mortality is in part a result of delayed recognition and treatment. Thus it is of utmost importance to diagnose and treat the primary pathology in cases where conventional treatment of abscess is not successful. Though western literature has shown that diverticular and neoplastic lesion of the bowel is a significant cause of secondary thigh abscess, tuberculosis should also be part of diagnosis in the developing nations. Drainage of the abscess with anti tubercular therapy improves survival.

### References

- Rotstein OD, Pruett TL, Simmons RL. Am J Surg. 1986 Mar;151(3):414-8. Thigh abscess. An uncommon presentation of intraabdominal sepsis
- 2. Rivera-HerrSera JL, Otheguy JN, Nieves-Ortega J, Fortuno RF. Bol Asoc Med P R. 1991 Sep;83(9):402-3. Painful inguinal mass: uncommon presentation of a retroperitoneal abscess.

- 3. Lorimer JW, Eldus LB. Invasive clostridium septicum infection in association with colorectal carcinoma. Can J Surg 1994; 37: 245-9
- Haiart DC, Stevenson P, Hartley RC. Leg pain: an uncommon presentation of perforated diverticular disease. J R Coll Surg Edinb 1989; 34: 17-20
- Peacock JE Jr. South Med J. 1982 May;75(5):623-5.Colonic perforation with thigh abscess: an unusual presentation of tuberculous spondylitis.
- 6. Mair WS, McAdam WA, Lee PW, Jepson K, Goligher JC. Br J Surg. 1977 Mar;64(3):205-9. Carcinoma of the large bowel presenting as a subcutaneous abscess of the thigh: a report of 4 cases.
- 7. El-Masry NS, Theodorou NA. Int Surg. 2002 Apr-Jun;87(2):61-4. Retroperitoneal perforation of the appendix presenting as right thigh abscess.
- 8. Gatt D. Postgrad Med J. 1985 Nov;61(721):1015-6. Appendix sepsis tracking along the lateral cutaneous nerve of the thigh.
- Cheng-Yin Tseng, Su- Pen Yang, Yuan-Jang Lee, Chang- Phone Fung et al. Chin Med J (Taipei) 1997; 60: 168-72. Tuberculous Arthritis of Sacroiliac Joint with abscess formation: A Case Report
- Mann GN, Scoggins CR, Adkins B. South Med J. 1997 Sep;90(9):949-51.Perforated cecal adenocarcinoma presenting as a thigh abscess.
- 11. Gutknecht DR. Clin Gastroenterol. 1997 Dec;25(4):685-7.Retroperitoneal abscess presenting as emphysema of the thigh.
- 12. Nicell P, Tabrisky J, Lindstrom R, Peter M. Surgery. 1975 Nov;78(5):555-9. Thigh emphysema and hip pain secondary to gastrointestinal perforation.

- 13. Tramoni G, Mohammedi I, Peguet O, Petit P. Ann Fr Anesth Reanim. 2001 Nov;20(9):803-6.Thigh cellulitis: atypical presentation of intra-abdominal infection.
- 14. Bohrer SP, Bodine J. Ann Emerg Med. 1983 Jan;12(1):42-4. Perforated cecal carcinoma presenting as thigh emphysema.
- 15. Fiss TW, Cigtay OS, Miele AJ, Twigg HL. Am J Roentgenol Radium Ther Nucl Med. 1975 Sep;125(1):226-33.Perforated viscus presenting with gas in the soft tissues (subcutaneous emphysema).
- 16. Muttarak M, Peh WC. Singapore Med J. 2002 Mar;43(3):161-6.Clinics in diagnostic imaging (71). Left iliopsoas abscess secondary to vertebral osteomyelitis.
- 17. Chankowsky J, Dupuis P, Gordon PH. Dis Colon Rectum. 2001 Nov;44(11):1711-3.Sigmoid diverticulitis presenting as a lower extremity abscess: report of a case.
- 18. Welch JP. Am J Surg. 1976 Mar;131(3):270-4.Unusual abscesses in perforating colorectal cancer.
- 19. Robbins PL, Sutherland DE, Najarian JS, Bernstein WC. Dis Colon Rectum. 1977 Mar;20(2):144-8. Emphysema of the leg as a presenting sign of large-intestinal perforation:report of two cases.
- 20. Marinella MA. South Med J. 1998 Apr;91(4):411.Perforated cecal adenocarcinoma manifested as thigh abscess.
- 21. Walker MJ, Mozes MF. Am Surg. 1981 Jan;47(1):45-8.Massive subcutaneous emphysema: an unusual presentation of jejunal perforation.
- 22. Gallagher E, Weingarten M, Swirsky M. N Y
  State J Med. 1982 Feb;82(2):21921.Carcinoma of colon appearing as
  subcutaneous emphysema of lower
  extremity.